

Patient # 1 Medical Notes

Stage 4 Wound over healing to Stage 3.

73 Y/O male DX: A.Fib, seizure disorder, Hypothyroidism, HTN, ASHD, SDAT, Parkinsons, BPH, OA
Wound noted on 11/7/05

Surgeons notes; 1/12/06 4X3X1 cm Pink Stage4, 2/8/06 2X3X1 cm Pink stage4, 2/23/06 2x3x1 Red stage 4,
3/03/06 2x3 pink stage 3

Treatment was performed with Erchonia® Laser on setting 3, for two minutes on wound sites.
Treatment began on 1/24/06 and concluded 2/24/06 with a total of 12 treatments.

Heel



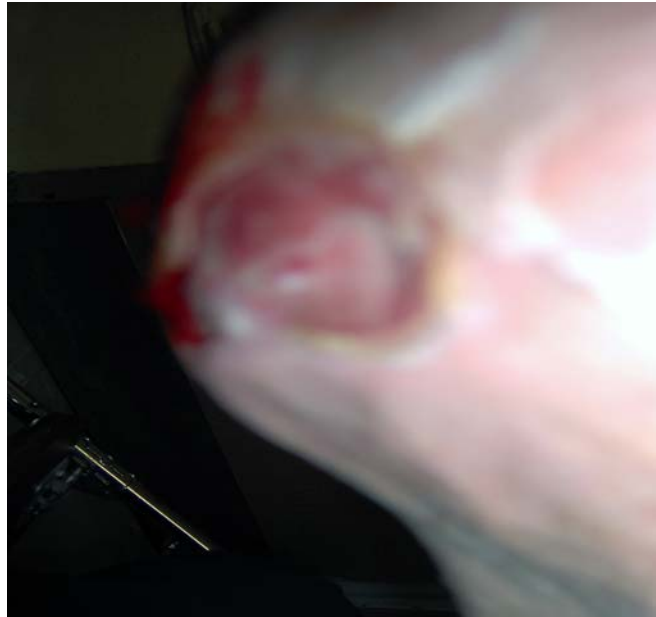

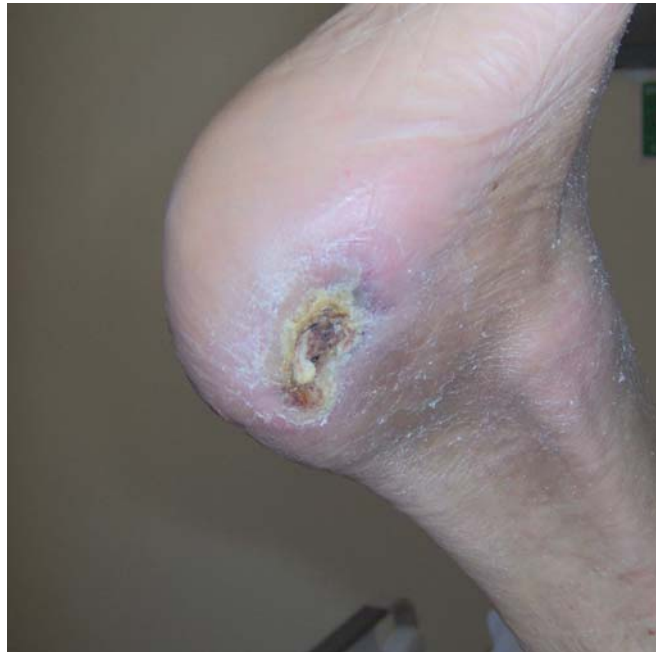

Patient # 2 Medical Notes

86 Y/O Female DX: Dementia, DM II, CAD Wound noted 4/22/03
2/9/06 2X3.5x2 No improvement noted

Treatment was performed with Erchonia® laser on setting 3, for two minutes on wound sites.
Treatment began on 1/24/06 and conclude 2/24/06 with a total of 12 treatments.

Sacral



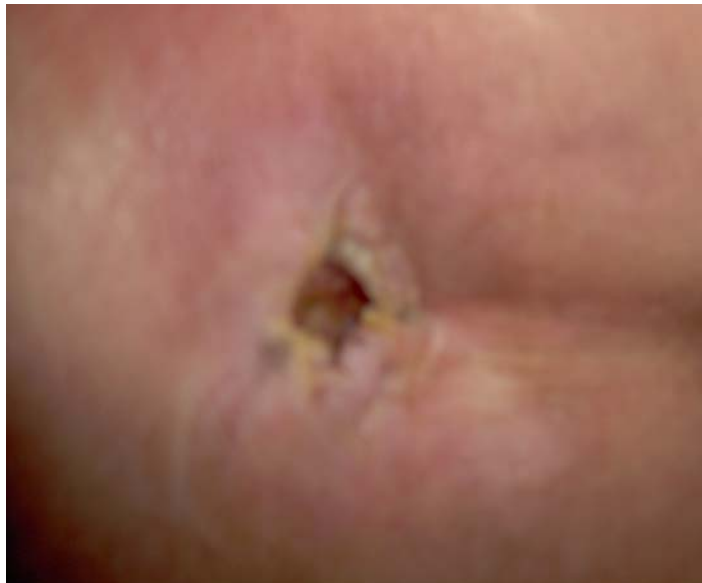

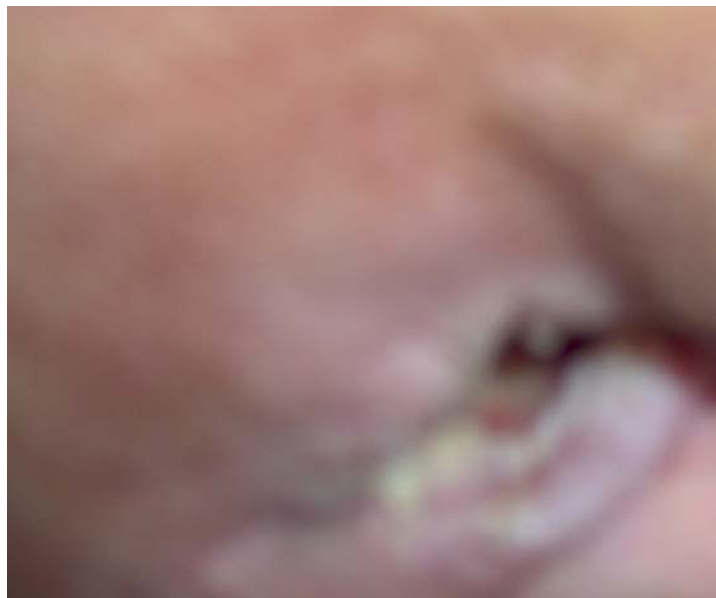

Patient # 3 Medical Notes

Stage 4 Wound B Healed , Wound A changed to Stage 2.

88 Y/O Female DX; Dementia, H/O B12 deficiency, Anemia of chronic disease, Multiple Ulcers
Elbow Wound noted 5/5/05 Second elbow wound noted 7/27/05

1/26/06 wound A 9x9 cm stage 4, wound B 3X3.5 stage 4

2/22/06 wound A 3X3 stage 2, wound B healed

Treatment was performed with Erchonia® Laser on setting 3, for two minutes on wound sites.

Treatment began on 1/24/06 and concluded 2/24/06 with a total of 12 treatments

Elbow



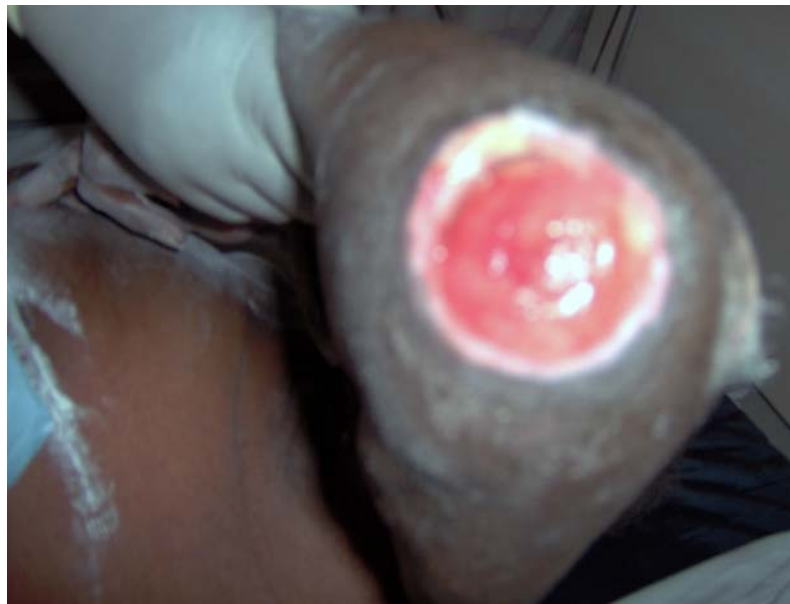

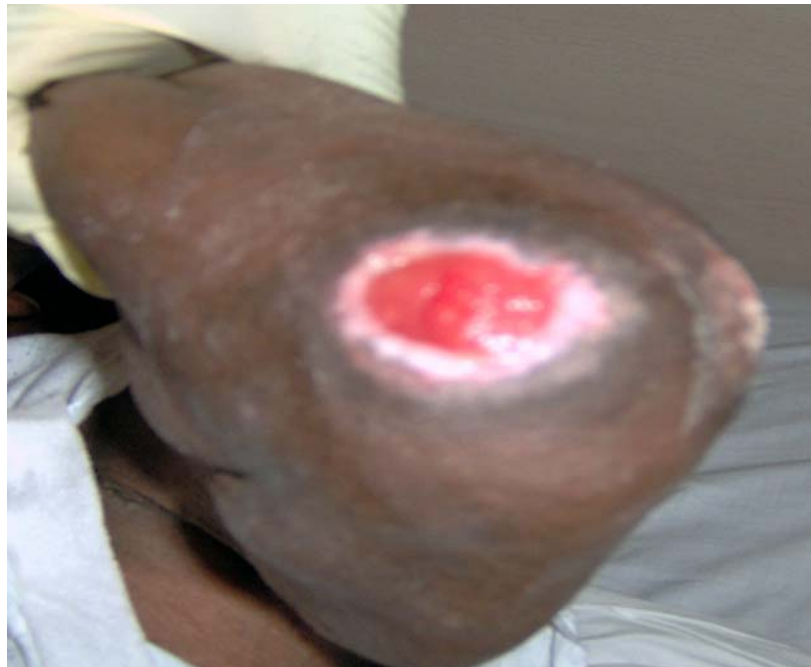

Patient # 4 Medical Notes

Stage 4 Wound Healing to Stage 1.

82 Y/O male DX; Parkinsons, Dementia with psychosis, Multiple decubiti

Wound of left hip noted on admission 12/22/05

1/18/06 4X3 stage 4, 2/09/06 2.5X2.5 stage 4, 2/23/06 1.1X 2 stage 3, 2/28/06 0.5X.5 stage 2,
3/14/06, 3/14/06 0.5X1 stage 1

Treatment was performed with Erchonia® Laser on setting 3, for two minutes on wound sites.

Treatment began on 1/24/06 and concluded 2/24/06 with a total of 12 treatments.

Hip



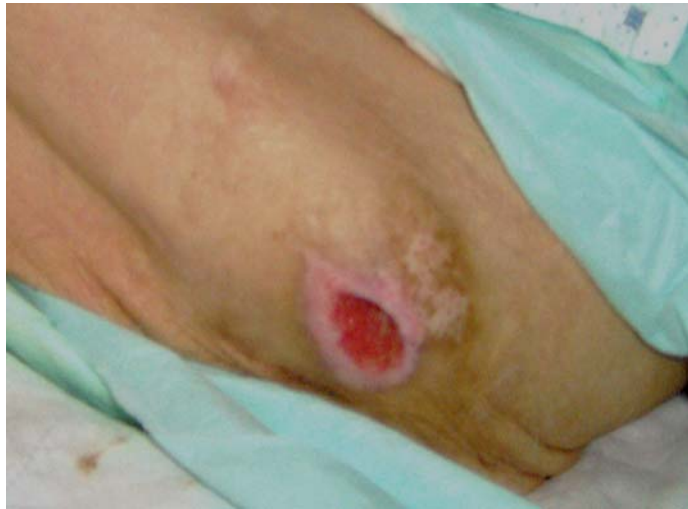

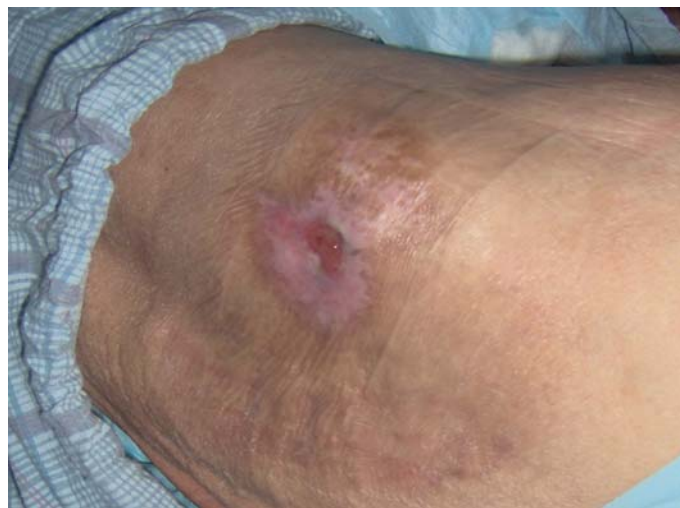

Patient # 5 Medical Notes

50 Y/O female DX; PVD, left leg ulcer, S/P graft, S/P failed graft, H/O IVD abuse, Anemia, HTN, L ankle ORIF, Hep C, Left lower lobe lobectomy in past.

Wound noted on admission 6/03/05

12/28/05 22X31 stasis, 2/09/06 29X36 stasis, 2/13/06 30x34 with noted decrease of anterior leg portion of wound to 26 stasis, 3/08/06 31x32 no eschar, only slough, 3/10/06 granulation noted

Treatment was performed with Erchonia® Laser on setting 3, for two minutes on wound sites.

Treatment began on 1/24/06 and concluded 2/24/06 with a total of 12 treatments.

Leg



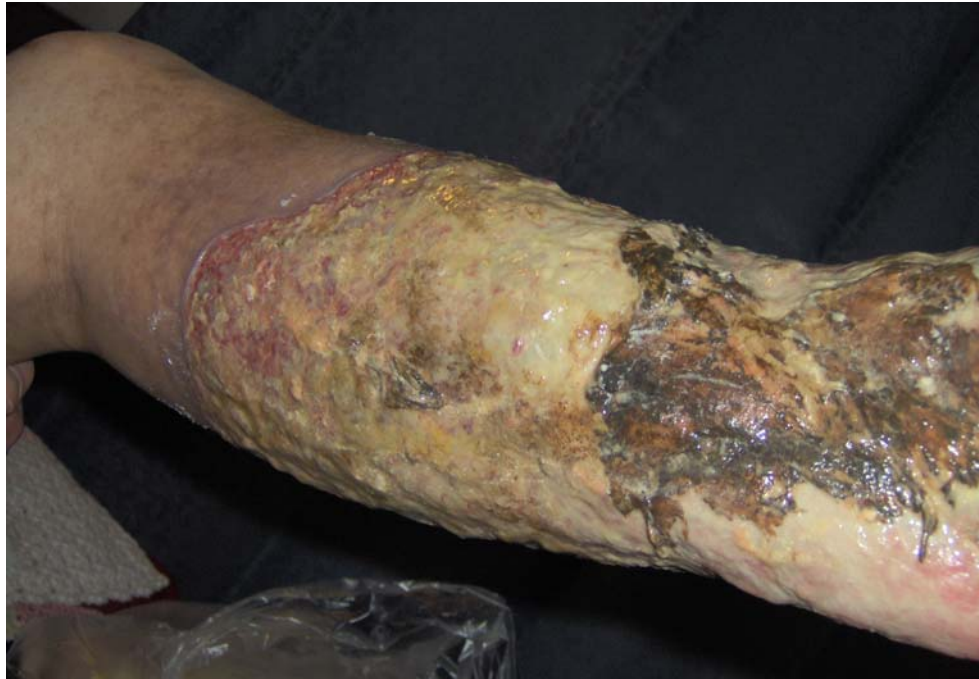

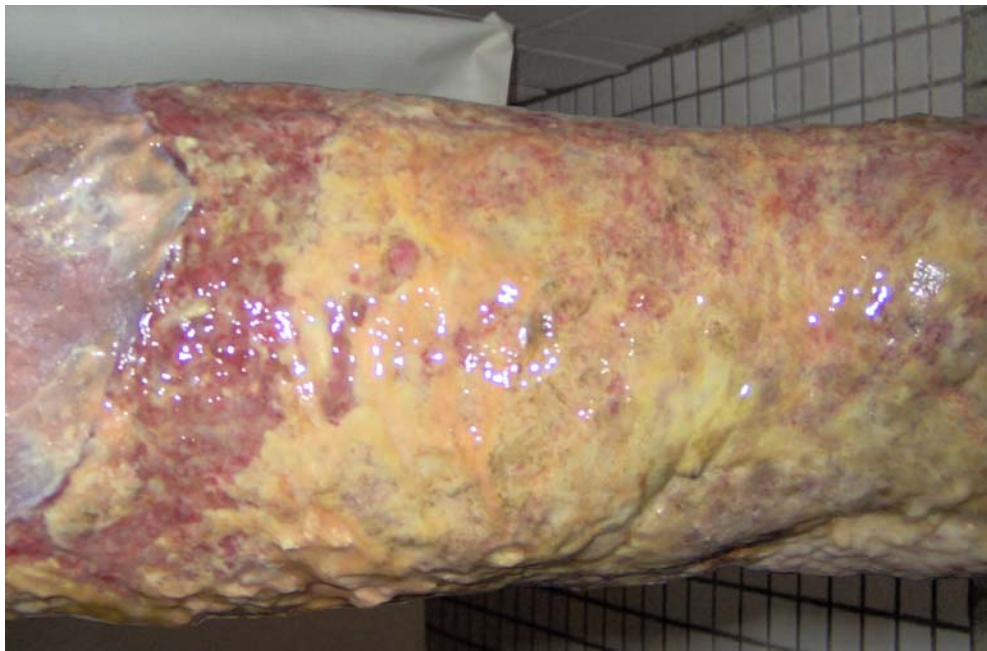

Patient # 6 Medical Notes

Stage 4 Wound over 2 years old healing.

94 Y/o Female DX; Depression, sacral pressure ulcer, SDAT, HTN

Wound noted on admission 6/18/03

1/14/06 4x3x.9 stage 4 pink, 1/25/06 4x3x.8 pink, 2/08/06 3x4x1.5 red,
2/23/06 4x5x1.5 red/pink, 3/13/06 4x3 stage 4 pink

Treatment was performed with Erchonia® Laser on setting 3, for two minutes on wound sites.
Treatment began on 1/24/06 and concluded 2/24/06 with a total of 12 treatments.

Sacral B



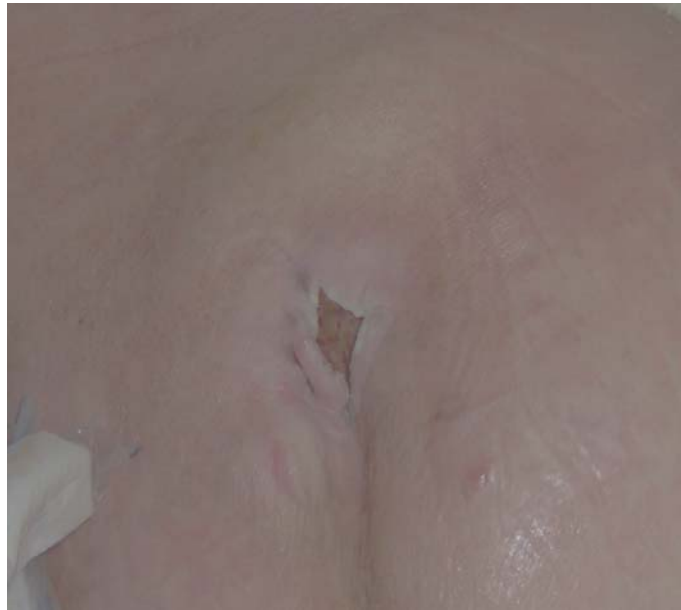

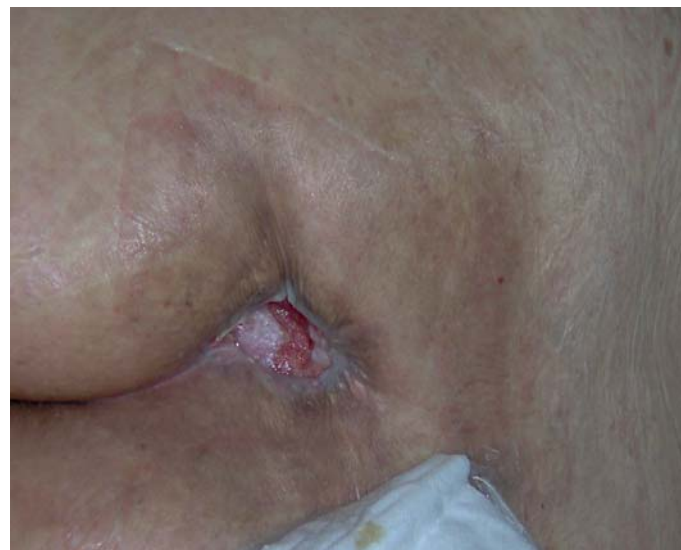

Patient # 7 Medical Notes

Stage 4 Wound over 5 years old healing, Secondary Wound Healed.

42 Y/O male S/P gunshot wound with paraplegia, multiple pressure ulcers stage 4, schizophrenia, UTI, NIDDM.

Wound noted on admission 9/24/99.

1/18/06 3x5 stage 4, 2/08/06 3x5.5x3 stage 4,
2/23/06 3x5.5x3 second wound developed at sacrum 3.5x2.5 stage 2,
2/28/06 primary wound 3x5x2 stage 4, secondary wound healed,
3/15/06 3x5x2 stage 4, 3/17/06 2x4x2.5 stage 4.

Treatment was performed with Erchonia® Laser on setting 3, for two minutes on wound sites.
Treatment began on 1/24/06 and concluded 2/24/06 with a total of 12 treatments.

Sacral M

